

Patient Name MRS. JANNATI	Client Name Vardaan Hospital, Sohna	Specimen Received 30/06/17
Age/Sex 28/F		Specimen Type Tissue
Patient ID 011706300155	Client Code MOLQ1255CM	Collection Date 30/06/17
Specimen ID MOLQ/B-481/17	Ref. Doctor DR. PARVEEN YADAV	Report Date 04/07/17

SURGICAL PATHOLOGY REPORT

Ectopic Pregnancy

DIAGNOSIS

ECTOPIC PREGNANCY

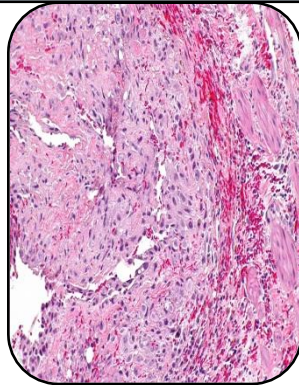

SPECIMEN

Ectopic Pregnancy

GROSS

- 1) Received two tissue pieces with blood clot.

Microscopy

- 1) Section examined shows Stromal cells and blood clot.
- 2) No trophoblastic cells and no villi seen.

Note : All biopsy specimen will be stored for 15 (fifteen) days, block and slides for 5 (five) years only from the time of receipt at the laboratory. No request, for any of the above, will be entertained after the due date.

Reference

- i) Rosai and Ackerman's Surgical Pathology.
- ii) Modern Surgical Pathology.

A handwritten signature in black ink, appearing to read 'Gulshan'.

Gulshan Yadav, MD
Consultant Pathologist

Report generated at MolQ Laboratory, Gurgaon