

Patient Name	MR. SUNIL GOEL	Client Name	Lifeaid Wellness Centre	Specimen Received	30/06/17
Age/Sex	21/M	Client Code	MOLQ1476CM	Specimen Type	Tissue
Patient ID	011706300034	Ref. Doctor		Collection Date	30/06/17
Specimen ID	MOLQ/B-479/17			Report Date	04/07/17

SURGICAL PATHOLOGY REPORT

Non specific inflammation, Fistula

DIAGNOSIS

NON SPECIFIC INFLAMMATION.

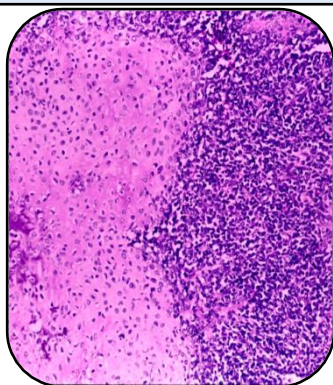

SPECIMEN

Fistula

GROSS

1) Received 2x2cm greyish white tissue piece.

Microscopy

1) Section examined shows fibrocollagenous tissue, squamous lining epithelium and inflammatory infiltrate (polymorphs and lymphocytes).

Note : All biopsy specimen will be stored for 15 (fifteen) days, block and slides for 5 (five) years only from the time of receipt at the laboratory. No request, for any of the above, will be entertained after the due date.

Reference

- i) Rosai and Ackerman's Surgical Pathology.
- ii) Modern Surgical Pathology.

Gulshan Yadav, MD
Consultant Pathologist