

Patient Name	MR. RAJEEV KUMAR	Client Name	Chirag Diagnostics	Specimen Received	28/06/17
Age/Sex	32/M	Client Code	MolQ1214CM	Specimen Type	Tissue
Patient ID	011706280007	Ref. Doctor		Collection Date	28/06/17
Specimen ID	MOLQ/B-475/17			Report Date	01/07/17

SURGICAL PATHOLOGY REPORT

Appendix, ACUTE APPENDICITIS.

DIAGNOSIS

ACUTE APPENDICITIS.

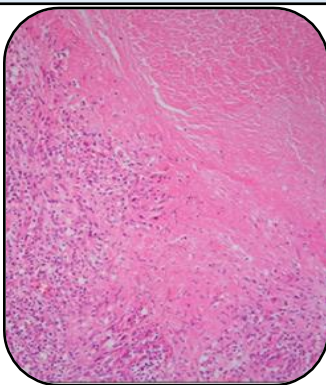

SPECIMEN

Appendix

GROSS

1) Received 3x1.8cm long appendix.

Microscopy

- 1) Section examined shows lymphoid follicles with ulcerative mucosa.
- 2) Deeper tissue shows inflammatory infiltrate.

Note : All biopsy specimen will be stored for 15 (fifteen) days, block and slides for 5 (five) years only from the time of receipt at the laboratory. No request, for any of the above, will be entertained after the due date.

Reference

- i) Rosai and Ackerman's Surgical Pathology.
- ii) Modern Surgical Pathology.

Gulshan Yadav, MD
Consultant Pathologist