

Patient Name	MRS. KUSUM	Client Name	Multispeciality Hospital- Gurgaon	Specimen Received	25/06/17
Age/Sex	47/F	Client Code	MOLQ1269P	Specimen Type	Tissue
Patient ID	011706250155	Ref. Doctor		Collection Date	25/06/17
Specimen ID	MOLQ/B-472/17			Report Date	29/06/17

SURGICAL PATHOLOGY REPORT

Leiomyoma, Uterus with Cervix.

DIAGNOSIS

LEIOMYOMA.

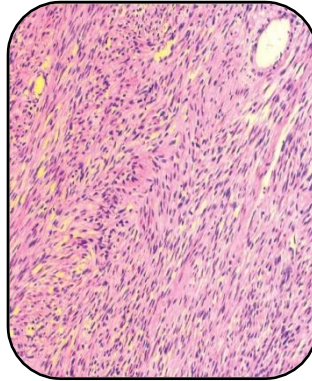

SPECIMEN

Uterus with Cervix.

GROSS

- 1) Received 10.5x5.2cm long uterus with cervix.
- 2) Cut section shows 2x3 cm long fibroid.

Microscopy

- 1) Section examined shows small endometrial glands in proliferative phase.
- 2) Myometrium shows muscle bundles.
- 3) Cervix shows mononuclear inflammatory cells.
- 4) Fibroid shows interlacing muscle bundles.

Note : All biopsy specimen will be stored for 15 (fifteen) days, block and slides for 5 (five) years only from the time of receipt at the laboratory. No request, for any of the above, will be entertained after the due date.

Reference

- i) Rosai and Ackerman's Surgical Pathology.
- ii) Modern Surgical Pathology.

Gulshan Yadav, MD
Consultant Pathologist