

Patient Name	MRS. ARTI	Client Name	Agarwal Pathology, Agra	Specimen Received	24/06/2017
Age/Sex	40/F	Client Code	MOLQ1420CM	Specimen Type	Tissue
Patient ID	011706240225	Ref. Doctor		Collection Date	24/06/2017
Specimen ID	MOLQ/B-464/17			Report Date	29/06/2017

SURGICAL PATHOLOGY REPORT

Product of conception, P.O.C

DIAGNOSIS

PRODUCT OF CONCEPTION.

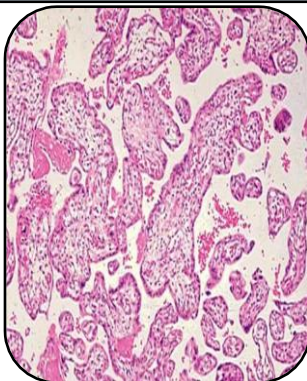

SPECIMEN

P.O.C

GROSS

1) Received multiple greyish white tissue pieces.

Microscopy

- 1) Section examined shows blood clot and Decidual cells.
- 2) No villi and trophoblastic cells seen.

Note : All biopsy specimen will be stored for 15 (fifteen) days, block and slides for 5 (five) years only from the time of receipt at the laboratory. No request, for any of the above, will be entertained after the due date.

Reference

- i) Rosai and Ackerman's Surgical Pathology.
- ii) Modern Surgical Pathology.

Gulshan Yadav, MD
Consultant Pathologist