

Patient Name	Mrs. PHOOL WATI	Client Name	Star Hospital	Specimen Received	12/06/2017
Age/Sex	65/F	Client Code	MOLQ1255CM	Specimen Type	Tissue
Patient ID	011706120163	Ref. Doctor		Collection	12/06/2017
Specimen ID	MOLQ/B-421/17			Report Date	22/06/2017

SURGICAL PATHOLOGY REPORT

Benign mesenchymal lesion, Lipoma

DIAGNOSIS

BENIGN MESENCHYMAL LESION.

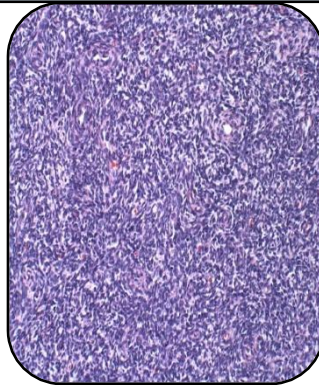

SPECIMEN

Lipoma

GROSS

1) Received 4x3cm greyish white tissue piece.

Microscopy

- 1) Section examined shows Squamous lining epithelium fibrocollagenous tissue, blood vessels.
- 2) No granuloma and no malignant cells seen.

Note : All biopsy specimen will be stored for 15 (fifteen)days, block and slides for 5(five) years only from the time of receipt at the laboratory. No request ,for any of the above ,will be entertained after the due date.

Reference

- i) Rosai and Ackerman's Surgical Pathology.
- ii) Modern Surgical Pathology.

Gulshan Yadav, MD
Consultant Pathologist

Report generated at MolQ Laboratory, Gurgaon