

Patient Name MR. MUKESH	Client Name Care Diagnostics centre	Specimen Received 21/06/2017
Age/Sex 44/M		Specimen Type Tissue
Patient ID 011706210177	Client Code MOLQ1522P	Collection Date 21/06/2017
Specimen ID MOLQ/B-453/17	Ref. Doctor	Report Date 26/06/2017

SURGICAL PATHOLOGY REPORT

Gall Bladder.

DIAGNOSIS

CHOLECYSTITIS WITH CHOLELITHIASIS.



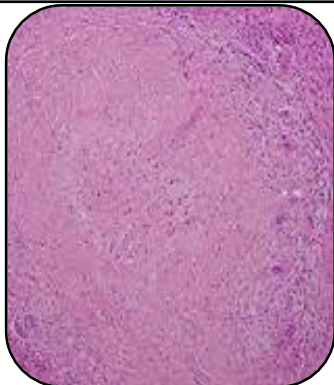

SPECIMEN

Gall Bladder.

GROSS

i) Received 5x2.4cm long gall bladder with stones.

Microscopy

1) Section examined shows ulcerative mucosa and rokitansky aschoff sinus with lymphocyte within fibrocollagenous tissue.

Note : All biopsy specimen will be stored for 15 (fifteen) days, block and slides for 5 (five) years only from the time of receipt at the laboratory. No request, for any of the above, will be entertained after the due date.

Reference

- i) Rosai and Ackerman's Surgical Pathology.
- ii) Modern Surgical Pathology.

A handwritten signature in black ink, appearing to read 'Gulshan'.

Gulshan Yadav, MD
Consultant Pathologist