Patient Name	MR. SALEEM AHMED	Client Name	Ghosh Path Lab	Specimen Received	18/06/17
Age/Sex	17/M			Specimen Type	Tissue
Patient ID	011706190040	Client Code	MOLQ1123CM	Collection Date	18/06/17
Specimen ID	MOLQ/B-444/17	Ref. Doctor		Report Date	22/06/17

SURGICAL PATHOLOGY REPORT

Colon Biopsy.

DIAGNOSIS

NON SPECIFIC INFLAMMATION..

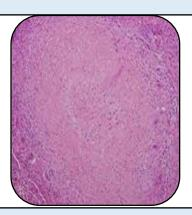

SPECIMEN

Colon Biopsy.

GROSS

1) Received 1x1cm greyish white tissue pieces.

Microscopy

1) Section examined shows fibrocollagenous tissue, adipose cells, blood vessels and mononuclear inflammatory cells and polymorphs.

Note : All biopsy specimen will be stored for 15 (fifteen)days, block and slides for 5(five) years only from the time of receipt at the laboratory. No request ,for any of the above ,will be entertained after the due date.

Reference

- i) Rosai and Ackerman's Surgical Pathology.
- ii) Modern Surgical Pathology.

Report generated at MolQ Laboratory, Gurgaon

Gulshan Yadav, MD Consultant Pathologist