

Patient Name	MR. SAPAN	Client Name	S.R. Diagnostics	Specimen Received	11/06/17
Age/Sex	32/M	Client Code	MolQ1528CM	Specimen Type	Tissue
Patient ID	011706110006	Ref. Doctor	R.M.H	Collection Date	11/06/17
Specimen ID	MOLQ/B-414/17			Report Date	21/06/17

SURGICAL PATHOLOGY REPORT

Lipoma , Right forearm Biopsy

DIAGNOSIS

LIPOMA.

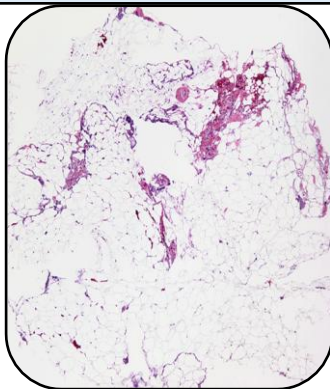

SPECIMEN:

Right forearm Biopsy

GROSS :

1) Received 2x3cm greyish white tissue piece.

Microscopy

1) Section examined shows mature adipose cells and small blood vessels.

Note : All biopsy specimen will be stored for 15 (fifteen)days, block and slides for 5(five) years only from the time of receipt at the laboratory. No request ,for any of the above ,will be entertained after the due date.

Reference

- i) Rosai and Ackerman's Surgical Pathology.
- ii) Modern Surgical Pathology.

Gulshan Yadav, MD
Consultant Pathologist