

| | | | | | |
|---------------------|---------------|--------------------|----------------|--------------------------|----------|
| Patient Name | MRS. ANJU | Client Name | Ghosh Path Lab | Specimen Received | 09/06/17 |
| Age/Sex | 42/F | Client Code | MOLQ1123CM | Specimen Type | Tissue |
| Patient ID | 011706100050 | Ref. Doctor | | Collection Date | 09/06/17 |
| Specimen ID | MOLQ/B-411/17 | | | Report Date | 22/06/17 |

SURGICAL PATHOLOGY REPORT

Gastroscopy.

DIAGNOSIS

Kindly correlate clinically and with endoscopic findings.

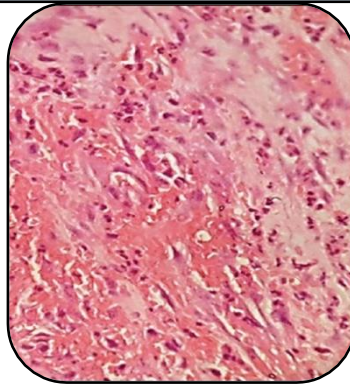

SPECIMEN

Gastroscopy

GROSS

1) Received multiple very tiny greyish white tissue pieces.

Microscopy

1) Section examined shows very scanty tissue and only few epithelial cells.

Note : All biopsy specimen will be stored for 15 (fifteen) days, block and slides for 5 (five) years only from the time of receipt at the laboratory. No request, for any of the above, will be entertained after the due date.

Reference

- i) Rosai and Ackerman's Surgical Pathology.
- ii) Modern Surgical Pathology.

Gulshan Yadav, MD
Consultant Pathologist