

<b>Patient Name</b>	MRS. SUDESH	<b>Client Name</b>	Kamal Hospital and Maternity Centre	<b>Specimen Received</b>	20/06/2017
<b>Age/Sex</b>	42/F	<b>Client Code</b>	MOLQ1329CM	<b>Specimen Type</b>	Tissue
<b>Patient ID</b>	011706200063	<b>Ref. Doctor</b>		<b>Collection Date</b>	20/06/2017
<b>Specimen ID</b>	MOLQ/B449/17			<b>Report Date</b>	26/06/2017

## SURGICAL PATHOLOGY REPORT

### Uterus with Cervix.

#### DIAGNOSIS

**CHRONIC CERVICITIS.**



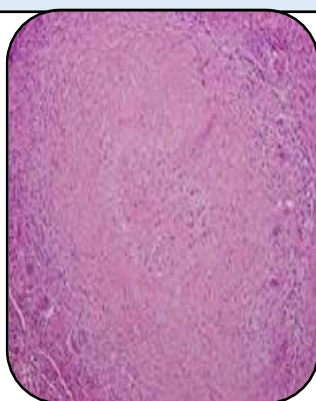

#### SPECIMEN

Uterus with Cervix.

#### GROSS

- 1) Received 9x4.5cm long uterus with cervix with unilateral adenaxa.
- 2) Ovary size 2x2.3cm.

#### Microscopy

- i) Section examined shows small endometrial glands in proliferative phase.
- ii) Myometrium shows muscle bundles.
- iii) Cervix shows mononuclear inflammatory cells.
- iv) Ovary shows leutal cyst and tube unremarkable.

**Note :** All biopsy specimen will be stored for 15 (fifteen) days, block and slides for 5 (five) years only from the time of receipt at the laboratory. No request, for any of the above, will be entertained after the due date.

#### Reference

- i) Rosai and Ackerman's Surgical Pathology.
- ii) Modern Surgical Pathology.

**Gulshan Yadav, MD**  
Consultant Pathologist