

Patient Name	MR. JITOO	Client Name	Vedic Hospital	Specimen Received	17/06/17
Age/Sex	28/M	Client Code	MOLQ1492CM	Specimen Type	Tissue
Patient ID	011706170036	Ref. Doctor		Collection Date	17/06/17
Specimen ID	MOLQ/B-432/17			Report Date	21/06/17

SURGICAL PATHOLOGY REPORT

Non specific inflammation, D2 Polyp

DIAGNOSIS

NON SPECIFIC INFLAMMATION.

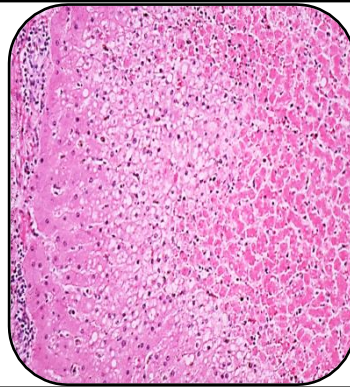

SPECIMEN

D2 Polyp

GROSS

1) Received multiple greyish white tissue pieces.

Microscopy

- 1) Section examined shows mucosal lining epithelium having columnar epithelium with oval nucleus.
- 2) Normal villi with cryptic ratio and normal intraepithelial lymphocytes. Deeper tissue shows submucosal glands and mononuclear inflammatory cells
- 3) No granuloma and no malignant cells seen.

Note : All biopsy specimen will be stored for 15 (fifteen)days, block and slides for 5(five) years only from the time of receipt at the laboratory. No request ,for any of the above ,will be entertained after the due date.

Reference

- i) Rosai and Ackerman's Surgical Pathology.
- ii) Modern Surgical Pathology.

A handwritten signature in black ink, appearing to read 'Gulshan', written over a white rectangular background.

Gulshan Yadav, MD
Consultant Pathologist