

Patient Name	MR. OM PARKESH	Client Name	Navjeevan Hospital (Rohtak)	Specimen Received	16/06/17
Age/Sex	74/M	Client Code	MOLQ 1297CM	Specimen Type	Tissue
Patient ID	011706160140	Ref. Doctor	DR. SANTOSH	Collection Date	16/06/17
Specimen ID	MOLQ/B-431/17			Report Date	21/06/17

SURGICAL PATHOLOGY REPORT

Benign prostatic Hyperplasia, T.U.R.P

DIAGNOSIS

BENIGN PROSTATIC HYPERPLASIA.

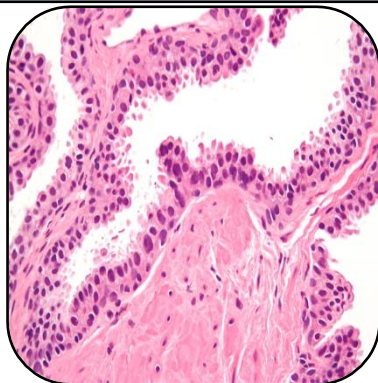

SPECIMEN

T.U.R.P

GROSS

- 1) Received multiple greyish white tissue pieces.

Microscopy

- 1) Section examined shows bilayered prostatic glands with columnar lining epithelium and projection in the lumen with small round to oval nucleus surrounded by large number of fibrocollagenous tissue and mononuclear inflammatory cells.

Note : All biopsy specimen will be stored for 15 (fifteen)days, block and slides for 5(five) years only from the time of receipt at the laboratory. No request ,for any of the above ,will be entertained after the due date.

Reference

- i) Rosai and Ackerman's Surgical Pathology.
- ii) Modern Surgical Pathology.

Gulshan Yadav, MD
Consultant Pathologist