

Patient Name	MRS. PRIYANKA THAKUR	Client Name	S.R. Diagnostics	Specimen Received	13/06/17
Age/Sex	32/F	Client Code	MolQ1528CM	Specimen Type	Tissue
Patient ID	011706130244	Ref. Doctor	FLORES HOSPITAL	Collection Date	13/06/17
Specimen ID	MOLQ/B-426/17			Report Date	21/06/17

SURGICAL PATHOLOGY REPORT

Cholecystitis with Cholelithiasis, Gall Bladder

DIAGNOSIS

CHOLECYSTITIS WITH CHOLELITHIASIS.

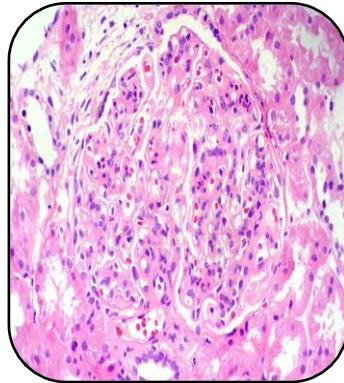

SPECIMEN:

Gall Bladder

GROSS :

- 1) Received 6x2.5cm long gall bladder greyish white with tiny stones.

Microscopy

- 1) Section examined shows ulcerative mucosa and Rokitansky-Aschoff sinuses with lymphocytes within fibrocollagenous tissue.

Note : All biopsy specimen will be stored for 15 (fifteen) days, block and slides for 5 (five) years only from the time of receipt at the laboratory. No request, for any of the above, will be entertained after the due date.

Reference

- i) Rosai and Ackerman's Surgical Pathology.
- ii) Modern Surgical Pathology.

Gulshan Yadav, MD
Consultant Pathologist