

Patient Name MR. ANKIT KAPILA	Client Name Star Hospital	Specimen Received 10/06/17
Age/Sex 27/M		Specimen Type Tissue
Patient ID 011706100188	Client Code MOLQ1255CM	Collection Date 10/06/17
Specimen ID MOLQ/B-412/17	Ref. Doctor	Report Date 21/06/17

SURGICAL PATHOLOGY REPORT

Non specific inflammation, pilo nidal sinus

DIAGNOSIS

NON SPECIFIC INFLAMMATION.

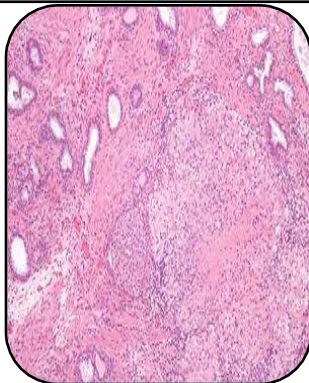

SPECIMEN

pilo nidal sinus

GROSS

1) Received 5x4.5cm greyish white tissue piece with skin and underling fat.

Microscopy

1) Section examined shows fibrocollagenous tissue with inflammatory cells and adipose cells.

Note : All biopsy specimen will be stored for 15 (fifteen)days, block and slides for 5(five) years only from the time of receipt at the laboratory. No request ,for any of the above ,will be entertained after the due date.

Reference

- i) Rosai and Ackerman's Surgical Pathology.
- ii) Modern Surgical Pathology.

Gulshan Yadav, MD
Consultant Pathologist

Report generated at MolQ Laboratory, Gurgaon