

<b>Patient Name</b>	MR. DEEPAK	<b>Client Name</b>	North Delhi Diagnostic	<b>Specimen Received</b>	16/06/2017
<b>Age/Sex</b>	28/M	<b>Client Code</b>	MOLQ1219P	<b>Specimen Type</b>	Tissue
<b>Patient ID</b>	011706160019	<b>Ref. Doctor</b>	SKY LINE HOSPITAL	<b>Collection Date</b>	16/06/2017
<b>Specimen ID</b>	MOLQ/B-429/17			<b>Report Date</b>	19/06/2017

## SURGICAL PATHOLOGY REPORT

### Circumcision skin.

#### DIAGNOSIS

**CHRONIC NON SPECIFIC INFLAMMATION.**

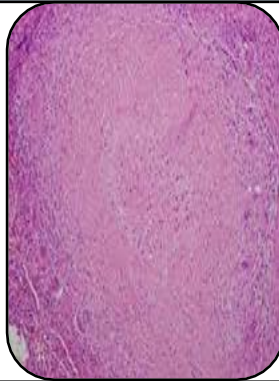

#### SPECIMEN:

Circumcision skin

#### GROSS:

- 1) Received 3x2cm and 4x2.5cm greyish white tissue piece with skin.

#### Microscopy

- 1) Section examined shows Squamous lining epithelium with mononuclear inflammatory cells and fibrocollagenous tissue.
- 2) No granuloma and no malignant cells seen.

**Note :** All biopsy specimen will be stored for 15 (fifteen)days, block and slides for 5(five) years only from the time of receipt at the laboratory. No request ,for any of the above ,will be entertained after the due date.

#### Reference

- i) Rosai and Ackerman's Surgical Pathology.
- ii) Modern Surgical Pathology.

A handwritten signature in black ink, appearing to read 'Gulshan'.

**Gulshan Yadav, MD**  
**Consultant Pathologist**