

Patient Name	Mast. HARSH	Client Name	North Delhi Diagnostic	Specimen Received	12/06/2017
Age/Sex	06/M	Client Code	MOLQ1219P	Specimen Type	Tissue
Patient ID	011706120023	Ref. Doctor	SKY LINE HOSPITAL	Collection Date	12/06/2017
Specimen ID	MOLQ/B-419/17			Report Date	19/06/2017

SURGICAL PATHOLOGY REPORT

Adenotonsill.

DIAGNOSIS

ADENOTONSILLITIS.

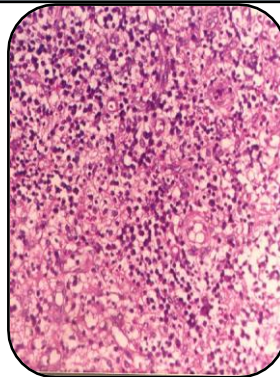

SPECIMEN:

Adenotonsill

GROSS:

1) Received Autolyzed three tissue pieces 2x2cm greyish white.

Microscopy

- 1) Section examined shows lining epithelium, fibrocollagenous tissue lymphoid follicles with lymphocytes and centrocytes.
- 2) No granuloma and no malignant cells seen.

Note : All biopsy specimen will be stored for 15 (fifteen)days, block and slides for 5(five) years only from the time of receipt at the laboratory. No request ,for any of the above ,will be entertained after the due date.

Reference

- i) Rosai and Ackerman's Surgical Pathology.
- ii) Modern Surgical Pathology.

Gulshan Yadav, MD
Consultant Pathologist