

Patient Name MR. DUSHANT	Client Name Star Hospital	Specimen Received 04/06/2017
Age/Sex 15/M		Specimen Type Tissue
Patient ID 011706040134	Client Code MOLQ1255CM	Collection Date 04/06/2017
Specimen ID MOLQ/B-400/17	Ref. Doctor	Report Date 15/06/2017

SURGICAL PATHOLOGY REPORT

Hypertrophid scar, Herniyal scar

DIAGNOSIS

HYPERTROPHID SCAR



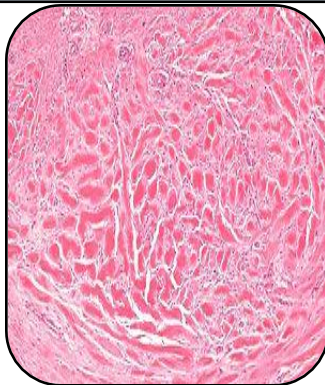

SPECIMEN

Herniyal scar

GROSS

- 1) Received 3x2cm greyish white tissue piece.

Microscopy

- 1) Section examined shows squamous lining epithelium with hyperkeratosis with fibrocollagenous tissue .
- 2) No granuloma and no malignant cells seen.

Note : All biopsy specimen will be stored for 15 (fifteen)days, block and slides for 5(five) years only from the time of receipt at the laboratory. No request ,for any of the above ,will be entertained after the due date.

Reference

- i) Rosai and Ackerman's Surgical Pathology.
- ii) Modern Surgical Pathology.

Gulshan Yadav, MD
Consultant Pathologist

Report generated at MolQ Laboratory, Gurgaon