

|                                     |                                   |                                     |
|-------------------------------------|-----------------------------------|-------------------------------------|
| <b>Patient Name</b> MR. ANKIT GUPTA | <b>Client Name</b> Star Hospital  | <b>Specimen Received</b> 01/06/2017 |
| <b>Age/Sex</b> 24/M                 |                                   | <b>Specimen Type</b> Tissue         |
| <b>Patient ID</b> 011706010184      | <b>Client Code</b> MOLQ1255CM     | <b>Collection Date</b> 01/06/2017   |
| <b>Specimen ID</b> MOLQ/B-261/17    | <b>Ref. Doctor</b> DR. AJAY KUMAR | <b>Report Date</b> 08/06/2017       |

## SURGICAL PATHOLOGY REPORT

### Lipoma, Lipoma

#### DIAGNOSIS

**LIPOMA**

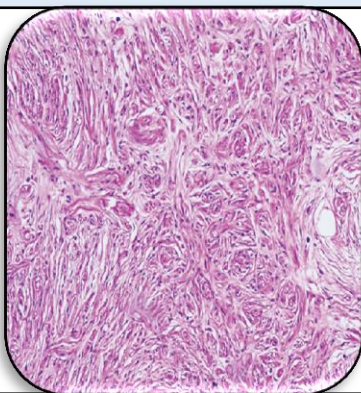

#### SPECIMEN

Lipoma

#### GROSS

1) Received 7x6cm greyish white tissue piece.

#### Microscopy

- 1) Section examined shows mature adipose cells.
- 2) No granuloma and no malignant cells seen.

**Note :** All biopsy specimen will be stored for 15 (fifteen)days, block and slides for 5(five) years only from the time of receipt at the laboratory. No request ,for any of the above ,will be entertained after the due date.

#### Reference

- i) Rosai and Ackerman's Surgical Pathology.
- ii) Modern Surgical Pathology.

A handwritten signature in black ink, appearing to read 'Gulshan'.

**Gulshan Yadav, MD**  
**Consultant Pathologist**

*Report generated at MolQ Laboratory, Gurgaon*