

Patient Name	BABY. TIYA KILHORE	Client Name	Lifeaid Wellness Centre	Specimen Received	27/05/2017
Age/Sex	11/F			Specimen Type	Tissue
Patient ID	011705270241	Client Code	MOLQ1476CM	Collection Date	27/05/2017
Specimen ID	MOLQ/B-383/17	Ref. Doctor		Report Date	06/06/2017

SURGICAL PATHOLOGY REPORT

Lipoma.

DIAGNOSIS

LIPOMA.

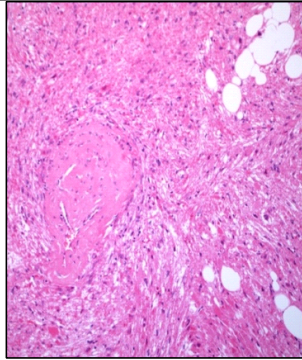

SPECIMEN

Lipoma

GROSS

1) Received 3x4cm fibrofatty greyish white tissue piece.

Microscopy

1. Section examined shows mature adipose cells.
2. No granuloma and no malignant cells seen.

Note : All biopsy specimen will be stored for 15 (fifteen) days, block and slides for 5 (five) years only from the time of receipt at the laboratory. No request, for any of the above, will be entertained after the due date.

Reference

- i) Rosai and Ackerman's Surgical Pathology.
- ii) Modern Surgical Pathology.

A handwritten signature in black ink, appearing to read 'Gulshan', written over a light blue rectangular background.

Gulshan Yadav, MD
Consultant Pathologist

Report generated at MolQ Laboratory, Gurgaon