

Patient Name	MRS. NEHA YADAV	Client Name	Lifeaid Wellness Centre	Specimen Received	24/05/2017
Age/Sex	28/F			Specimen Type	Tissue
Patient ID	011705240164	Client Code	MOLQ1476CM	Collection Date	24/05/2017
Specimen ID	MOLQ/B-373/17	Ref. Doctor		Report Date	03/05/2017

SURGICAL PATHOLOGY REPORT

Acute Appendicitis, Appendix.

DIAGNOSIS

ACUTE APPENDICITIS.

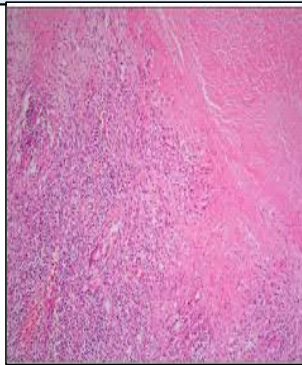

SPECIMEN

Appendix.

GROSS

- 1) Received 6x5cm long appendix.
- 2) Cut section shows fecolith with tiny tissue pieces.

Microscopy

1. Section examined shows lymphoid follicles with ulcerative mucosa.
2. Deeper tissue shows inflammatory infiltrate .

Note : All biopsy specimen will be stored for 15 (fifteen)days, block and slides for 5(five) years only from the time of receipt at the laboratory. No request ,for any of the above ,will be entertained after the due date.

Reference

- i) Rosai and Ackerman's Surgical Pathology.
- ii) Modern Surgical Pathology.

A handwritten signature in black ink, appearing to read 'Gulshan', written over a light-colored rectangular background.

Gulshan Yadav, MD
Consultant Pathologist

Report generated at MolQ Laboratory, Gurgaon