

Patient Name	MRS. SHAKUNTLA	Client Name	Narula Hospital	Specimen Received	27/05/2017
Age/Sex	40/F	Client Code	MOLQ1046CM	Specimen Type	Tissue
Patient ID	011705270044	Ref. Doctor		Collection Date	27/05/2017
Specimen ID	MOLQ/B-382/17			Report Date	30/05/2017

SURGICAL PATHOLOGY REPORT

Chronic Cervicitis, Cervical Biopsy.

DIAGNOSIS

CHRONIC CERVICITIS.

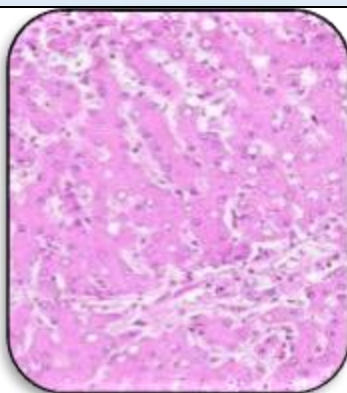

SPECIMEN

Cervical Biopsy.

GROSS

1. Received multiple greyish white tissue pieces.

Microscopy

1. Section examined shows Squamous lining epithelium having small round nucleus with mononuclear inflammatory cells and endocervical cells with RBC.
2. No malignant cells seen.

Note : All biopsy specimen will be stored for 15 (fifteen) days, block and slides for 5 (five) years only from the time of receipt at the laboratory. No request, for any of the above, will be entertained after the due date.

Reference

- i) Rosai and Ackerman's Surgical Pathology.
- ii) Modern Surgical Pathology.

Gulshan Yadav, MD
Consultant Pathologist