

<b>Patient Name</b> MR.OMBIR SINGH-IPD-A 2666	<b>Client Name</b> S.R. Diagnostics	<b>Specimen Received</b> 25/05/2017
<b>Age/Sex</b> 29/M		<b>Specimen Type</b> Tissue
<b>Patient ID</b> 011705230106	<b>Client Code</b> MolQ1528CM	<b>Collection Date</b> 25/05/2017
<b>Specimen ID</b> MOLQ/B-374/17	<b>Ref. Doctor</b> RAJ MAHENDRA HOSPITAL	<b>Report Date</b> 27/05/2017

## SURGICAL PATHOLOGY REPORT

### Gall Bladder.

#### DIAGNOSIS

**CHOLECYSTITIS WITH CHOLELITHIASIS.**

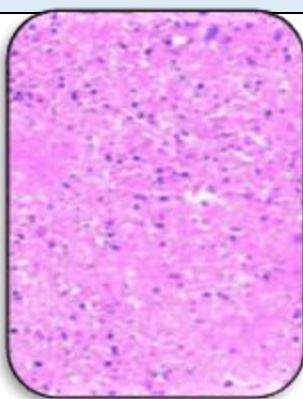

**SPECIMEN:**  
Gall Bladder.

**GROSS :**

- 1) Received 6.5x4.2cm long gall bladder with stones .

**Microscopy**

- 1) Section examined shows ulcerative mucosa and rokitansky aschoff sinus with lymphocyte within fibrocollagenous tissue.

**Note :** All biopsy specimen will be stored for 15 (fifteen) days, block and slides for 5 (five) years only from the time of receipt at the laboratory. No request, for any of the above, will be entertained after the due date.

**Reference**

- i) Rosai and Ackerman's Surgical Pathology.
- ii) Modern Surgical Pathology.

**Gulshan Yadav, MD**  
Consultant Pathologist