

Patient Name	MRS KIRAN BALA	Client Name	ApexCiti Hospital	Specimen Received	24/05/2017
Age/Sex	36/F	Client Code		Specimen Type	Tissue
Patient ID	011705240063	Ref. Doctor		Collection Date	24/05/2017
Specimen ID	MOLQ/B-371/17			Report Date	27/05/2017

SURGICAL PATHOLOGY REPORT

Gall Bladder.

DIAGNOSIS

CHOLECYSTITIS WITH CHOLELITHIASIS.

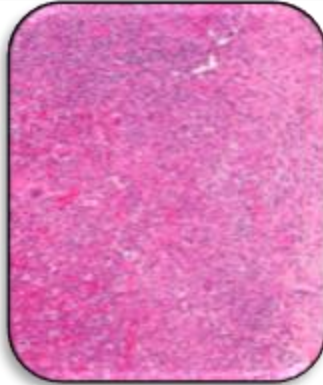

SPECIMEN

Gall Bladder.

GROSS

- 1) Received 7x3.2cm long gall bladder.
- 2) Cut section shows tiny stones.

Microscopy

- 1) Section examined shows ulcerative mucosa and rokitansky aschoff sinus with lymphocyte within fibrocollagenous tissue.

Note : All biopsy specimen will be stored for 15 (fifteen) days, block and slides for 5 (five) years only from the time of receipt at the laboratory. No request, for any of the above, will be entertained after the due date.

Reference

- i) Rosai and Ackerman's Surgical Pathology.
- ii) Modern Surgical Pathology.

A handwritten signature in black ink, appearing to read 'Gulshan', written over a white rectangular background.

Gulshan Yadav, MD
Consultant Pathologist