

Patient Name	MR. RAJENDRA KUMAR	Client Name	Ghosh Path Lab	Specimen Received	23/05/2017
Age/Sex	58/M	Client Code	MOLQ1123CM	Specimen Type	Tissue
Patient ID	011705230090	Ref. Doctor	GHOSH PATH LAB	Collection Date	23/05/2017
Specimen ID	MOLQ/B-365/17			Report Date	27/05/2017

SURGICAL PATHOLOGY REPORT

Gastroscopic Biopsy.

DIAGNOSIS

NON SPECIFIC INFLAMMATION.

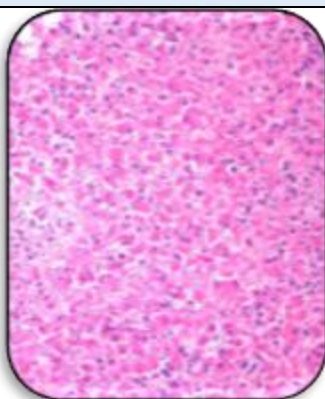

SPECIMEN

Gastroscopic Biopsy.

GROSS

- 1) Received tiny greyish white tissue piece.

Microscopy

- 1) Section examined shows mucosal lining epithelium having cuboidal cells with small basal nucleus.
- 2) Submucosa shows glands and mononuclear inflammatory cells.
- 3) No granuloma and no malignant cells seen.

Note : All biopsy specimen will be stored for 15 (fifteen) days, block and slides for 5 (five) years only from the time of receipt at the laboratory. No request, for any of the above, will be entertained after the due date.

Reference

- i) Rosai and Ackerman's Surgical Pathology.
- ii) Modern Surgical Pathology.

A handwritten signature in black ink, appearing to read 'Gulshan', written over a white rectangular background.

**Gulshan Yadav, MD
Consultant Pathologist**