

Patient Name	Mrs. BALA	Client Name	Gobind Hospital	Specimen Received	21/05/2017
Age/Sex	60/F	Client Code	MOLQ1232CM	Specimen Type	Tissue
Patient ID	011705210146	Ref. Doctor		Collection Date	21/05/2017
Specimen ID	MOLQ/B-360/17			Report Date	27/05/2017

SURGICAL PATHOLOGY REPORT

Chronic Cervicitis, Uterus Prolapse.

DIAGNOSIS

CHRONIC CERVICITIS.

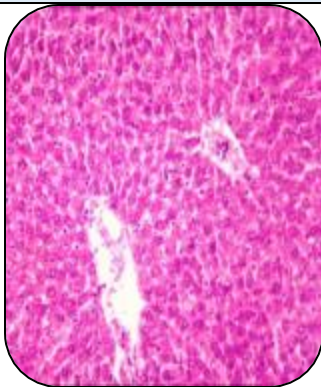

SPECIMEN

Uterus Prolapse.

GROSS

- i) Received 8x3.4cm long uterus with cervix and bilateral adnexa.
- ii) Ovary size 3x1.5cm and 2x2.1cm.

Microscopy

- 1) Section examined shows small endometrial glands in proliferative phase.
- 2) Myometrium shows muscle bundles.
- 3) Cervix shows epidermization.
- 4) Ovary shows luteal cyst and tube unremarkable.
- 5) Other ovary shows luteal cyst and tube unremarkable.

Note : All biopsy specimen will be stored for 15 (fifteen) days, block and slides for 5 (five) years only from the time of receipt at the laboratory. No request, for any of the above, will be entertained after the due date.

Reference

- i) Rosai and Ackerman's Surgical Pathology.
- ii) Modern Surgical Pathology.

Gulshan Yadav, MD
Consultant Pathologist