

Patient Name	MRS. MAYA DEVI	Client Name	Shree BalaJi Path Lab	Specimen Received	18/05/2017
Age/Sex	47/F	Client Code	MOLQ1079P	Specimen Type	Tissue
Patient ID	011705180100			Collection Date	18/05/2017
Specimen ID	MOLQ/B-356/17	Ref. Doctor		Report Date	24/05/2017

SURGICAL PATHOLOGY REPORT

Chronic Cervicitis, Uterus with Cervix.

DIAGNOSIS

CHRONIC CERVICITIS.

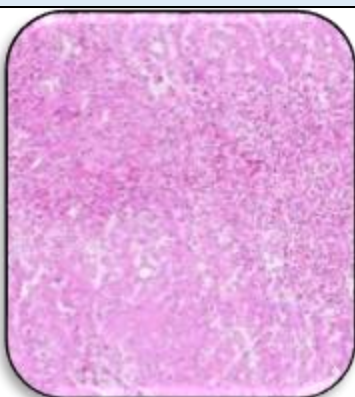

SPECIMEN

Uterus with Cervix.

GROSS

1. Received 9x4cm long uterus with cervix. 3x3 cm ovary and 3x5cm.

Microscopy

1. Section examined shows small endometrial glands in proliferative phase.
2. Myometrium shows muscle bundles.
3. Cervix shows mononuclear inflammatory cells.
4. Ovary shows luteal cyst and haemorrhagic cyst.
5. Tube unremarkable.
6. Other ovary shows luteal cyst and tube unremarkable.

Note : All biopsy specimen will be stored for 15 (fifteen) days, block and slides for 5 (five) years only from the time of receipt at the laboratory. No request, for any of the above, will be entertained after the due date.

Reference

- i) Rosai and Ackerman's Surgical Pathology.
- ii) Modern Surgical Pathology.

Gulshan Yadav, MD
Consultant Pathologist