

Patient Name	MS. MEENAKSHI	Client Name	ApexCiti Hospital	Specimen Received	18/05/2017
Age/Sex	23/F	Client Code		Specimen Type	Tissue
Patient ID	011705180050	Ref. Doctor	DR. VANDANA	Collection Date	18/05/2017
Specimen ID	MOLQ/B-355/17			Report Date	24/05/2017

SURGICAL PATHOLOGY REPORT

H mole (Molar pregnancy), POC.

DIAGNOSIS

H MOLE (MOLAR PREGNANCY).

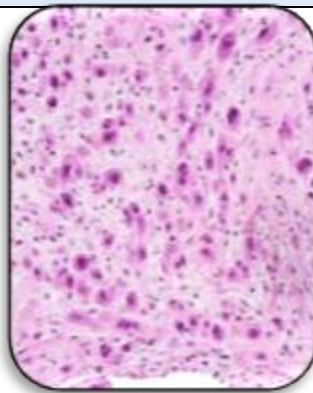

SPECIMEN

POC.

GROSS

1) Received multiple greyish white tissue pieces.

Microscopy

1) Section examined shows trophoblastic cells with hydropic changes.

Note : All biopsy specimen will be stored for 15 (fifteen) days, block and slides for 5 (five) years only from the time of receipt at the laboratory. No request, for any of the above, will be entertained after the due date.

Reference

- i) Rosai and Ackerman's Surgical Pathology.
- ii) Modern Surgical Pathology.

Gulshan Yadav, MD
Consultant Pathologist