

Patient Name	MRS. RINKU W/O RAVINDER	Client Name	Health Medicos, Rohtak	Specimen Received	16/05/2017
Age/Sex	31/F	Client Code	MOLQ1394CM	Specimen Type	Tissue
Patient ID	011705160186	Ref. Doctor		Collection Date	16/05/2017
Specimen ID	MOLQ/B-350/17			Report Date	24/05/2017

SURGICAL PATHOLOGY REPORT

Endometrial.

DIAGNOSIS

KINDLY CORRELATE CLINICALLY.



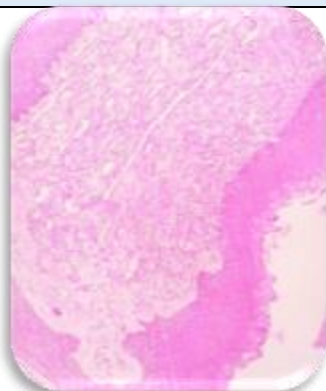

SPECIMEN

Endometrial.

GROSS

- i) Received very scanty tissue pieces greyish white.

Microscopy

- 1) Section examined shows only RBC and inflammatory cells.
- 2) No endometrial glands seen in sample provided.

Note : All biopsy specimen will be stored for 15 (fifteen) days, block and slides for 5 (five) years only from the time of receipt at the laboratory. No request, for any of the above, will be entertained after the due date.

Reference

- i) Rosai and Ackerman's Surgical Pathology.
- ii) Modern Surgical Pathology.

Gulshan Yadav, MD
Consultant Pathologist