

Patient Name	Mrs. VANDANA NAGPAL	Client Name	Sa tyam Hospital, Ma da nPuri	Specimen Received	16/05/2017
Age/Sex	37/F	Client Code	MOLQ1413CM	Specimen Type	Tissue
Patient ID	011705160088	Ref. Doctor		Collection Date	16/05/2017
Specimen ID	MOLQ/B-349/17			Report Date	23/05/2017

SURGICAL PATHOLOGY REPORT

Benign Cystic Lesion, Nodule.

DIAGNOSIS

Benign Cystic Lesion.

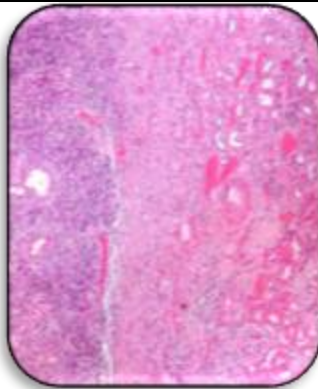

SPECIMEN

Nodule.

GROSS

1) Received 1x1cm greyish white tissue piece.

Microscopy

- 1) Section examined shows large number of keratin flakes and RBC with fibrocollagenous tissue.
- 2) Section also shows glands.

Note : All biopsy specimen will be stored for 15 (fifteen) days, block and slides for 5 (five) years only from the time of receipt at the laboratory. No request, for any of the above, will be entertained after the due date.

Reference

- i) Rosai and Ackerman's Surgical Pathology.
- ii) Modern Surgical Pathology.

Gulshan Yadav, MD
Consultant Pathologist

Report generated at MolQ Laboratory, Gurgaon