

Patient Name	MR. HARI SINGH	Client Name	ApexCiti Hospital	Specimen Received	08/05/2017
Age/Sex	50/M	Client Code		Specimen Type	Tissue
Patient ID	011705080062	Ref. Doctor	DR. MK SAXENA	Collection Date	08/05/2017
Specimen ID	MOLQ/B-328/17			Report Date	23/05/2017

SURGICAL PATHOLOGY REPORT

Non specific Inflammation, Anal Fissure.

DIAGNOSIS

NON SPECIFIC INFLAMMATION.



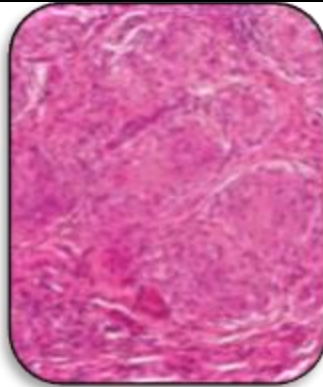

SPECIMEN

Anal Fissure.

GROSS

1) Received two tissue pieces 1x2cm greyish white tissue piece.

Microscopy

- 1) Section examined shows Squamous lining epithelium.
- 2) Deeper tissue shows fibrocollagenous tissue and inflammatory cells.

Note : All biopsy specimen will be stored for 15 (fifteen) days, block and slides for 5 (five) years only from the time of receipt at the laboratory. No request, for any of the above, will be entertained after the due date.

Reference

- i) Rosai and Ackerman's Surgical Pathology.
- ii) Modern Surgical Pathology.

A handwritten signature in black ink, appearing to read 'Gulshan', written over a white rectangular background.

Gulshan Yadav, MD
Consultant Pathologist