

| | | | | | |
|---------------------|--------------------|--------------------|------------------|--------------------------|------------|
| Patient Name | MRS. SANTOSH YADAV | Client Name | S.R. Diagnostics | Specimen Received | 16/05/2017 |
| Age/Sex | 45/F | Client Code | MolQ1528CM | Specimen Type | Tissue |
| Patient ID | 011705160189 | Ref. Doctor | FLORES HOSPITAL | Collection Date | 16/05/2017 |
| Specimen ID | MOLQ/B-351/17 | | | Report Date | 20/05/2017 |

SURGICAL PATHOLOGY REPORT

Cholecystitis with Cholelithiasis, Gall Bladder.

DIAGNOSIS

CHOLECYSTITIS WITH CHOLELITHIASIS.



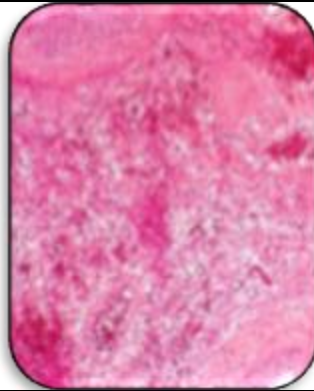

SPECIMEN:
Gall Bladder.

GROSS :

- 1) Received 8x2.7cm long gall bladder.
- 2) Cut section shows stones .

Microscopy

- 1) Section examined shows ulcerative mucosa and rokitansky aschoff sinus with lymphocyte within fibrocollagenous tissue

Note : All biopsy specimen will be stored for 15 (fifteen) days, block and slides for 5 (five) years only from the time of receipt at the laboratory. No request, for any of the above, will be entertained after the due date.

Reference

- i) Rosai and Ackerman's Surgical Pathology.
- ii) Modern Surgical Pathology.

Gulshan Yadav, MD
Consultant Pathologist