

<b>Patient Name</b>	MRS. RUPA	<b>Client Name</b>	Ghosh Path Lab	<b>Specimen Received</b>	12/05/2017
<b>Age/Sex</b>	30/F	<b>Client Code</b>	MOLQ1123CM	<b>Specimen Type</b>	Tissue
<b>Patient ID</b>	011705120076	<b>Ref. Doctor</b>		<b>Collection Date</b>	12/05/2017
<b>Specimen ID</b>	MOLQ/B-340/17			<b>Report Date</b>	19/05/2017

## SURGICAL PATHOLOGY REPORT

### Ovarian Cyst.

#### DIAGNOSIS

D/D

1. CYST ADENOMA.
2. SIMPLE OVARIAN CYST.



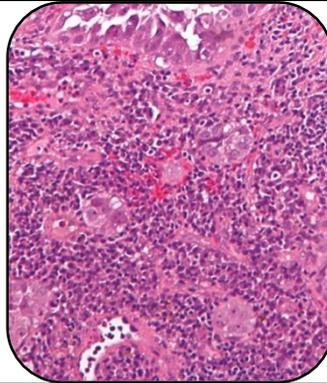

#### SPECIMEN

Vertebrae Tissue.

#### GROSS

- 1) Received 4x5cm cystic greyish white tissue piece uniloculated .

#### Microscopy

- 1) Section examined shows lining epithelium with cuboidal cells and small round to oval nucleus with stromal cells.
- 2) No granuloma and no malignant cells seen.

**Note :** All biopsy specimen will be stored for 15 (fifteen)days, block and slides for 5(five) years only from the time of receipt at the laboratory. No request ,for any of the above ,will be entertained after the due date.

#### Reference

- i) Rosai and Ackerman's Surgical Pathology.
- ii) Modern Surgical Pathology.

A handwritten signature in black ink, appearing to read 'Gulshan'.

**Gulshan Yadav, MD**  
**Consultant Pathologist**