

Patient Name	MR. PURAN SINGH	Client Name	Brijanand Path Lab	Specimen Received	05/05/2017
Age/Sex	28/M	Client Code	MOLQ1133P	Specimen Type	Tissue
Patient ID	011705050047	Ref. Doctor		Collection Date	05/05/2017
Specimen ID	MOLQ/B-315/17			Report Date	14/05/2017

SURGICAL PATHOLOGY REPORT

Non specific inflammation, Duodenal Perforation

DIAGNOSIS

NON SPECIFIC INFLAMMATION.

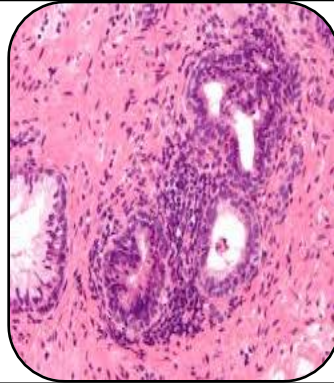

SPECIMEN

Duodenal Perforation

GROSS

1. Received very tiny greyish white tissue pieces.

Microscopy

1. Section examined shows stromal cells and inflammatory cells.
2. No granuloma and no malignant cells seen.

Note : All biopsy specimen will be stored for 15 (fifteen) days, block and slides for 5 (five) years only from the time of receipt at the laboratory. No request, for any of the above, will be entertained after the due date.

Reference

- i) Rosai and Ackerman's Surgical Pathology.
- ii) Modern Surgical Pathology.

Gulshan Yadav, MD
Consultant Pathologist

Report generated at MolQ Laboratory, Gurgaon