

Patient Name	MR. VIKASH	Client Name	Gobind Hospital	Specimen Received	26/04/2017
Age/Sex	18/M	Client Code	MOLQ1232P	Specimen Type	Tissue
Patient ID	011704260132	Ref. Doctor		Collection Date	26/04/2017
Specimen ID	MOLQ/B-303/17			Report Date	02/05/2017

SURGICAL PATHOLOGY REPORT

Hyperkeratosis Lesion, Swelling back

DIAGNOSIS

HYPERKERATOSIS LESION.

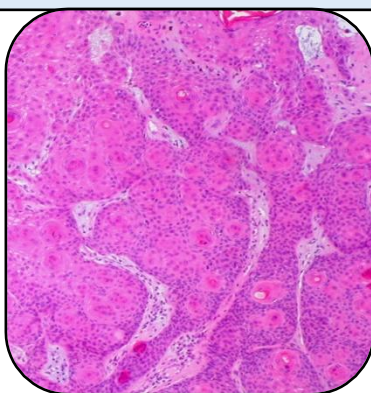

SPECIMEN

Swelling back

GROSS

1) Received 2x1.2cm greyish white tissue piece.

Microscopy

- 1) Section examined shows Squamous lining epithelium having round to oval nucleus with hyperkeratosis.
- 2) Dermis shows fibrocollagenous tissue.

Note : All biopsy specimen will be stored for 15 (fifteen)days, block and slides for 5(five) years only from the time of receipt at the laboratory. No request ,for any of the above ,will be entertained after the due date.

Reference

- i) Rosai and Ackerman's Surgical Pathology.
- ii) Modern Surgical Pathology.

Gulshan Yadav, MD
Consultant Pathologist