

<b>Patient Name</b>	MR. VIJAY PAL	<b>Client Name</b>	S.R. Diagnostics	<b>Specimen Received</b>	25/04/2017
<b>Age/Sex</b>	20/M	<b>Client Code</b>	MolQ1528CM	<b>Specimen Type</b>	Tissue
<b>Patient ID</b>	011704250078	<b>Ref. Doctor</b>	R.M.H	<b>Collection Date</b>	25/04/2017
<b>Specimen ID</b>	MOLQ/B-294/17			<b>Report Date</b>	02/04/2017

## SURGICAL PATHOLOGY REPORT

### Chronic infective Lesion, Right perianal tissue

#### DIAGNOSIS

CHRONIC INFECTIVE LESION.

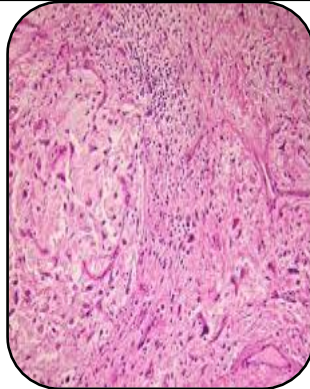

#### SPECIMEN:

Right perianal tissue

#### GROSS :

1) Received 3x2.8cm fibrofatty tissue piece with skin.

#### Microscopy

- 1) Section examined shows fibrocollagenous tissue with mononuclear inflammatory cells.
- 2) No granuloma and no malignant cells seen.

**Note :** All biopsy specimen will be stored for 15 (fifteen) days, block and slides for 5 (five) years only from the time of receipt at the laboratory. No request, for any of the above, will be entertained after the due date.

#### Reference

- i) Rosai and Ackerman's Surgical Pathology.
- ii) Modern Surgical Pathology.

**Gulshan Yadav, MD**  
Consultant Pathologist