

| | | | | | |
|---------------------|-----------------|--------------------|----------------|--------------------------|------------|
| Patient Name | MR. AMREET KAUR | Client Name | Ghosh Path Lab | Specimen Received | 24/04/2017 |
| Age/Sex | 50/M | Client Code | MOLQ1123CM | Specimen Type | Tissue |
| Patient ID | 011704240150 | Ref. Doctor | | Collection Date | 24/04/2017 |
| Specimen ID | MOLQ/B-290/17 | | | Report Date | 02/05/2017 |

SURGICAL PATHOLOGY REPORT

Non specific inflammation, Buccal mucosa

DIAGNOSIS

NON SPECIFIC INFLAMMATION.

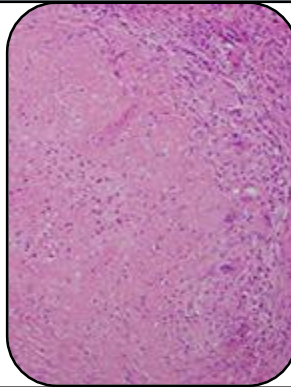

SPECIMEN

Buccal mucosa.

GROSS

1) Received 1x1cm greyish white tissue piece.

Microscopy

- 1) Section examined shows Squamous lining epithelium having round to oval nucleus.
- 2) Deeper tissue shows fibrocollagenous tissue and inflammatory cells.
- 3) No granuloma and no malignant cells seen.
- 4) No hyperkeratosis or acanthosis or no dysplasia seen.

Note : All biopsy specimen will be stored for 15 (fifteen)days, block and slides for 5(five) years only from the time of receipt at the laboratory. No request ,for any of the above ,will be entertained after the due date.

Reference

- i) Rosai and Ackerman's Surgical Pathology.
- ii) Modern Surgical Pathology.

A handwritten signature in black ink, appearing to read 'Gulshan', written over a white rectangular background.

Gulshan Yadav, MD
Consultant Pathologist