

Patient Name MRS. SUMAN	Client Name Star Hospital	Specimen Received 23/04/2017
Age/Sex 30/F		Specimen Type Tissue
Patient ID 011704230164	Client Code MOLQ1255CM	Collection Date 23/04/2017
Specimen ID MOLQ/B-288/17	Ref. Doctor DR. DEEP SHIKHA	Report Date 29/04/2017

SURGICAL PATHOLOGY REPORT

Right Rapture tubal ectopic

DIAGNOSIS

RIGHT TUBAL ECTOPIC PREGNANCY.

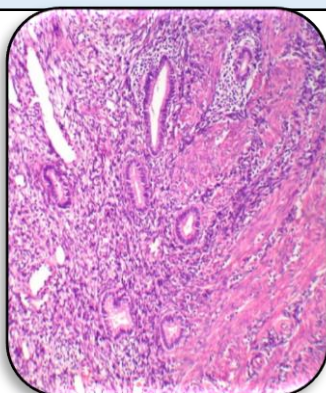

SPECIMEN

Right Rapture tubal ectopic .

GROSS

1) Received 3x3.6cm greyish white tissue with blood clot.

Microscopy

- 1) Section examined shows tubal lining epithelium with blood clot.
- 2) No granuloma and no malignant cells seen.

Note : All biopsy specimen will be stored for 15 (fifteen)days, block and slides for 5(five) years only from the time of receipt at the laboratory. No request ,for any of the above ,will be entertained after the due date.

Reference

- i) Rosai and Ackerman's Surgical Pathology.
- ii) Modern Surgical Pathology.

Gulshan Yadav, MD
Consultant Pathologist

Report generated at MolQ Laboratory, Gurgaon