

<b>Patient Name</b>	MRS. MEENA	<b>Client Name</b>	Kamal Hospital and	<b>Specimen Received</b>	14/04/2017
<b>Age/Sex</b>	24/F		Maternity Centre	<b>Specimen Type</b>	Tissue
<b>Patient ID</b>	011704140149	<b>Client Code</b>	MOLQ1329CM	<b>Collection Date</b>	14/04/2017
<b>Specimen ID</b>	MOLQ/B-274/17	<b>Ref. Doctor</b>		<b>Report Date</b>	20/04/2017

## SURGICAL PATHOLOGY REPORT

**Both Fallopian tube confirmed and unremarkable, Both Fallopian tube**

### DIAGNOSIS

**BOTH FALLOPIAN TUBE CONFIRMED AND UNREMARKABLE.**

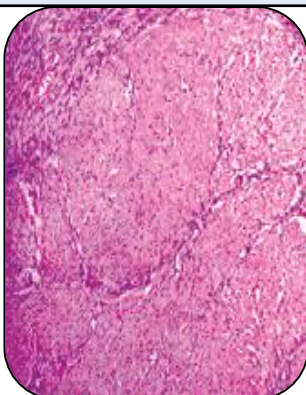

### SPECIMEN

Both Fallopian tube

### GROSS

1) Received 2x0.5cm two greyish white tissue pieces.

### Microscopy

1) Section examined shows tubular lining epithelium and Stroma.

**Note :** All biopsy specimen will be stored for 15 (fifteen)days, block and slides for 5(five) years only from the time of receipt at the laboratory. No request ,for any of the above ,will be entertained after the due date.

### Reference

- i) Rosai and Ackerman's Surgical Pathology.
- ii) Modern Surgical Pathology.

**Gulshan Yadav, MD**  
Consultant Pathologist