

<b>Patient Name</b>	MRS. BIMLA	<b>Client Name</b>	Swastik Path Lab,	<b>Specimen Received</b>	07/04/2017
<b>Age/Sex</b>	48/F		Badshahpur	<b>Specimen Type</b>	Tissue
<b>Patient ID</b>	011704070165	<b>Client Code</b>	MolQ1512P	<b>Collection Date</b>	07/04/2017
<b>Specimen ID</b>	MOLQ/B-254/17	<b>Ref. Doctor</b>		<b>Report Date</b>	14/04/2017

## SURGICAL PATHOLOGY REPORT

### Benign ovarian cyst.(? Dermoid), Ovarian mass

#### DIAGNOSIS

**BENIGN OVARIAN CYST.(? DERMOID)**

**ADVICE: KINDLY CORRELATE RADIOLOGICALLY AND TUMOUR MARKER STUDIES.**

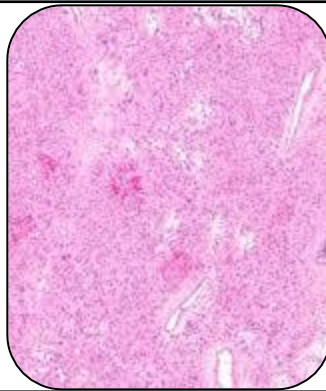

#### GROSS

#### SPECIMEN

Ovarian mass

- 1) Received two tissue pieces 0.5x0.5cm greyish white.

#### Microscopy

- 1) Section examined shows ovarian stromal cells, mature adipose cells, fibrocollagenous tissue, blood vessels squamous epithelial cells.
- 2) No granuloma and no malignant cells in sample received.

**Note :** All biopsy specimen will be stored for 15 (fifteen)days, block and slides for 5(five) years only from the time of receipt at the laboratory. No request ,for any of the above ,will be entertained after the due date.

#### Reference

- i) Rosai and Ackerman's Surgical Pathology.
- ii) Modern Surgical Pathology.

A handwritten signature in black ink, appearing to read 'Gulshan'.

**Gulshan Yadav, MD**  
**Consultant Pathologist**