

Patient Name	MRS. NEELAM TYAGI	Client Name	S.R. Diagnostics	Specimen Received	07/04/2017
Age/Sex	29/F	Client Code	MolQ1528CM	Specimen Type	Tissue
Patient ID	011704070111	Ref. Doctor		Collection Date	07/04/2017
Specimen ID	MOLQ/B-253/17			Report Date	14/04/2017

SURGICAL PATHOLOGY REPORT

Acute Appendicitis , Appendix

DIAGNOSIS

ACUTE APPENDICITIS.

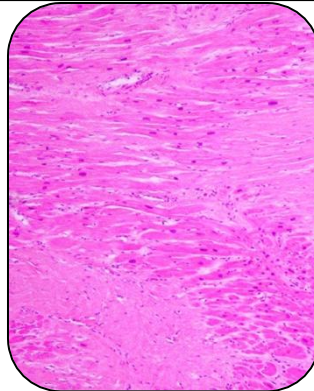

SPECIMEN:

Appendix

GROSS :

- 1) Received 5.1cm greyish white tissue piece. Cut section shows fecolith.

Microscopy

- 1) Section examined shows lymphoid follicles with ulcerative mucosa.
- 2) Dermis tissue shows inflammatory infiltrate.

Note : All biopsy specimen will be stored for 15 (fifteen)days, block and slides for 5(five) years only from the time of receipt at the laboratory. No request ,for any of the above ,will be entertained after the due date.

Reference

- i) Rosai and Ackerman's Surgical Pathology.
- ii) Modern Surgical Pathology.

Gulshan Yadav, MD
Consultant Pathologist