

Patient Name	MRS. KAMLESH I	Client Name	Lifeaid Wellness Centre	Specimen Received	07/04/2017
Age/Sex	45/F	Client Code	MOLQ1476CM	Specimen Type	Tissue
Patient ID	011704070015	Ref. Doctor		Collection Date	07/04/2017
Specimen ID	MOLQ/B-250/17			Report Date	13/04/2017

SURGICAL PATHOLOGY REPORT

Benign epidermal cyst, Cyst sebaceous

DIAGNOSIS

BENIGN EPIDERMAL CYST.

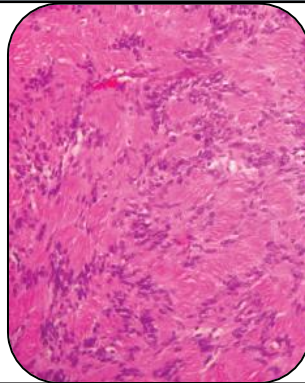

SPECIMEN

Cyst sebaceous

GROSS

1) Received 1x2.1cm greyish white tissue piece.

Microscopy

- 1) Section examined shows fibrocollagenous tissue mature adipose cells and keratin flakes.
- 2) No granuloma and no malignant cells seen.

Note : All biopsy specimen will be stored for 15 (fifteen)days, block and slides for 5(five) years only from the time of receipt at the laboratory. No request ,for any of the above ,will be entertained after the due date.

Reference

- i) Rosai and Ackerman's Surgical Pathology.
- ii) Modern Surgical Pathology.

Gulshan Yadav, MD
Consultant Pathologist