

Patient Name	MR. KARTAR SINGH	Client Name	RG Stone Urology & Laparoscopy Hospital	Specimen Received	06/04/2017
Age/Sex	65/M	Client Code	MOLQ1550CM	Specimen Type	Tissue
Patient ID	011704060136	Ref. Doctor		Collection Date	06/04/2017
Specimen ID	MOLQ/B-245/17			Report Date	14/04/2017

SURGICAL PATHOLOGY REPORT

Cystitis, Bladder mucosal biopsy

DIAGNOSIS

CYSTITIS.

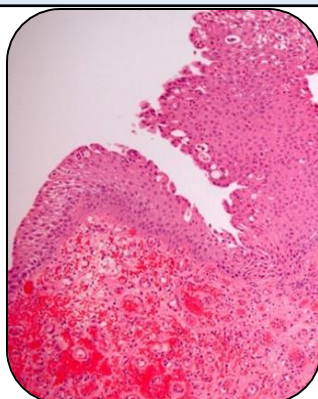

SPECIMEN:

Bladder mucosal biopsy

GROSS :

- 1) Received very tiny tissue pieces greyish white.

Microscopy

- 1) Section examined shows stromal cells with oval nucleus, blood vessels and inflammatory infiltrate (lymphocytes, plasma cells and polymorphs).
- 2) No malignant cells seen.

Note : All biopsy specimen will be stored for 15 (fifteen) days, block and slides for 5 (five) years only from the time of receipt at the laboratory. No request, for any of the above, will be entertained after the due date.

Reference

- i) Rosai and Ackerman's Surgical Pathology.
- ii) Modern Surgical Pathology.

A handwritten signature in black ink, appearing to read 'Gulshan', written over a light blue rectangular background.

Gulshan Yadav, MD
Consultant Pathologist