

Patient Name	MR. SALIL MAHESHWARI	Client Name	Lifeaid Wellness Centre	Specimen Received	03/04/2017
Age/Sex	28/M	Client Code	MOLQ1476CM	Specimen Type	Tissue
Patient ID	011704030250	Ref. Doctor		Collection Date	03/04/2017
Specimen ID	MOLQ/B-236/17			Report Date	13/04/2017

SURGICAL PATHOLOGY REPORT

Benign mesenchymal lesion, Nodule growth right leg.

DIAGNOSIS

BENIGN MESENCHYMAL LESION.

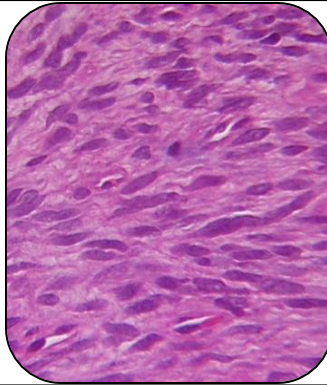

SPECIMEN

Nodule growth right leg.

GROSS

1) Received 1x1cm greyish white tissue piece.

Microscopy

- 1) Section examined shows Squamous lining epithelium having round to oval nucleus with hyperkeratosis and Parakeratosis.
- 2) Basal layer shows melanin pigment.
- 3) Dermis shows fibrocollagenous tissue, blood vessels, glands, hair follicles and mononuclear inflammatory cells.

Note : All biopsy specimen will be stored for 15 (fifteen)days, block and slides for 5(five) years only from the time of receipt at the laboratory. No request ,for any of the above ,will be entertained after the due date.

Reference

- i) Rosai and Ackerman's Surgical Pathology.
- ii) Modern Surgical Pathology.

Gulshan Yadav, MD
Consultant Pathologist

Report generated at MolQ Laboratory, Gurgaon