

Patient Name	MR. HANSRAJ	Client Name	Chetanya Hospital	Specimen Received	02/04/2017
Age/Sex	40/M	Client Code	MOLQ1255CM	Specimen Type	Tissue
Patient ID	011704020137	Ref. Doctor	DR.JAGBIR	Collection Date	02/04/2017
Specimen ID	MOLQ/B-232/17			Report Date	13/04/2017

SURGICAL PATHOLOGY REPORT

Benign mesenchymal Lesion, Right Thigh

DIAGNOSIS

BENIGN MESENCHYMAL LESION.

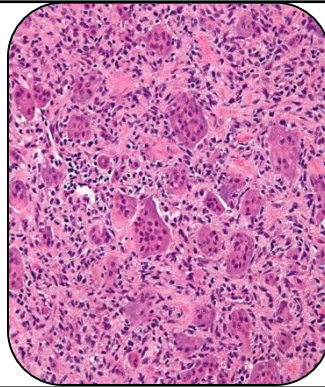

SPECIMEN

Right Thigh.

GROSS

1) Received 4x3cm greyish white tissue piece with skin.

Microscopy

- 1) Section examined shows Squamous lining epithelium having round to oval nucleus with melanin pigment in the basal layer.
- 2) Dermis shows fibrocollagenous tissue and large number of blood vessels with mononuclear inflammatory cells.

Note : All biopsy specimen will be stored for 15 (fifteen)days, block and slides for 5(five) years only from the time of receipt at the laboratory. No request ,for any of the above ,will be entertained after the due date.

Reference

- i) Rosai and Ackerman's Surgical Pathology.
- ii) Modern Surgical Pathology.

Gulshan Yadav, MD
Consultant Pathologist