

Patient Name	MRS. ABHA SHIRIVASTVA	Client Name	Star Hospital	Specimen Received	01/04/2017
Age/Sex	44/F	Client Code	MOLQ1255CM	Specimen Type	Tissue
Patient ID	011704010144	Ref. Doctor	DR. DEEP SHIKHA	Collection Date	01/04/2017
Specimen ID	MOLQ/B-231/17			Report Date	06/04/2017

SURGICAL PATHOLOGY REPORT

Secretory phase with simple hyperplasia without Atypia , Endometrium Biopsy

DIAGNOSIS

SECRETORY PHASE WITH SIMPLE HYPERPLASIA WITHOUT ATYPIA.



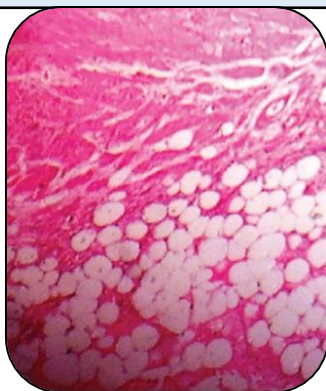

SPECIMEN

Endometrium Biopsy.

GROSS

- 1) Received multiple greyish white tissue pieces.

Microscopy

- 1) Section examined shows few small endometrial glands having small round to oval nucleus with vacuoles and squamous metaplasia.
- 2) Few glands are cystically dilated. Stroma shows mononuclear inflammatory cells.
- 3) No malignant cells seen in sample received.

Note : All biopsy specimen will be stored for 15 (fifteen)days, block and slides for 5(five) years only from the time of receipt at the laboratory. No request ,for any of the above ,will be entertained after the due date.

Reference

- i) Rosai and Ackerman's Surgical Pathology.
- ii) Modern Surgical Pathology.

Gulshan Yadav, MD
Consultant Pathologist

Report generated at MolQ Laboratory, Gurgaon