

Patient Name	MR. G.P KAUSHIK	Client Name	Shree Bala Ji Path Lab	Specimen Received	29/03/2017
Age/Sex	83/M	Client Code	MOLQ1079P	Specimen Type	Tissue
Patient ID	011703290223			Collection Date	29/03/2017
Specimen ID	MOLQ/B-217/17	Ref. Doctor		Report Date	06/04/2017

SURGICAL PATHOLOGY REPORT

Non specific inflammation , Left Buccal Mucosa (Cheek)

DIAGNOSIS

NON SPECIFIC INFLAMMATION.

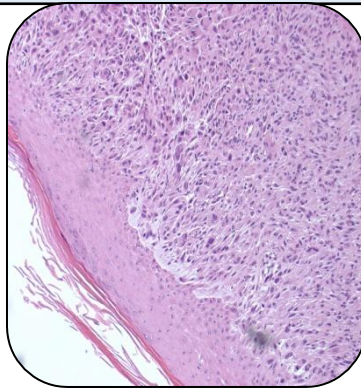

SPECIMEN

Left Buccal Mucosa (Cheek)

GROSS

1) Received multiple greyish white tissue pieces.

Microscopy

- 1) Section examined shows squamous lining epithelium having small round nucleus.
- 2) Deeper tissue shows fibrocollagnous tissue and mononuclear inflammatory cells.
- 3) No granuloma and no malignant cells seen.

Note : All biopsy specimen will be stored for 15 (fifteen)days, block and slides for 5(five) years only from the time of receipt at the laboratory. No request ,for any of the above ,will be entertained after the due date.

Reference

- i) Rosai and Ackerman's Surgical Pathology.
- ii) Modern Surgical Pathology.

Gulshan Yadav, MD
Consultant Pathologist

Report generated at MolQ Laboratory, Gurgaon