

Patient Name	MRS. MAMTA	Client Name	City Diagnostics	Specimen Received	30/03/2017
Age/Sex	40/F	Client Code	MOLQ1214P	Specimen Type	Tissue
Patient ID	011703300166	Ref. Doctor		Collection Date	30/03/2017
Specimen ID	MOLQ/B-220/17			Report Date	04/04/2017

SURGICAL PATHOLOGY REPORT

Keratinous cyst, Lump Lower Breast.

DIAGNOSIS

KERATINOUS CYST.

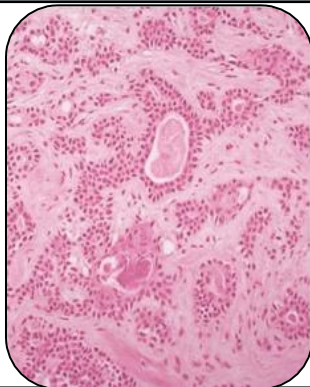

SPECIMEN

Lump Lower Breast

GROSS

1) Received 1x1cm three greyish white tissue pieces.

Microscopy

- 1) Section examined shows squamous lining epithelium with keratin flakes, fibrocollagenous tissue, blood vessels.
- 2) No granuloma and no malignant cells seen.

Note : All biopsy specimen will be stored for 15 (fifteen) days, block and slides for 5 (five) years only from the time of receipt at the laboratory. No request, for any of the above, will be entertained after the due date.

Reference

- i) Rosai and Ackerman's Surgical Pathology.
- ii) Modern Surgical Pathology.

Gulshan Yadav, MD
Consultant Pathologist