

Patient Name	MRS. URMILA RAWAT	Client Name	S.R. Diagnostics	Specimen Received	30/03/2017
Age/Sex	43/F	Client Code	MolQ1528CM	Specimen Type	Tissue
Patient ID	011703300164	Ref. Doctor	R.M.H	Collection Date	30/03/2017
Specimen ID	MOLQ/B-218/17			Report Date	01/04/2017

SURGICAL PATHOLOGY REPORT

Cholecystitis , Gall Bladder.

DIAGNOSIS

CHOLECYSTITIS .

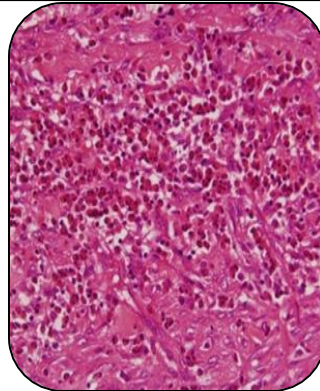

SPECIMEN:

Gall Bladder.

GROSS :

1) Received 4x1.6cm long gall bladder with no stones.

Microscopy

i) Section examined shows ulcerative mucosa and Rokitansky-Aschoff sinuses with lymphocytes within fibrocollagenous tissue.

Note : All biopsy specimens will be stored for 15 (fifteen) days, block and slides for 5 (five) years only from the time of receipt at the laboratory. No request, for any of the above, will be entertained after the due date.

Reference

- i) Rosai and Ackerman's Surgical Pathology.
- ii) Modern Surgical Pathology.

Gulshan Yadav, MD
Consultant Pathologist