

Patient Name	MR. BHARAT	Client Name	Dhanwantri X-Ray Lab	Specimen Received	25/03/2017
Age/Sex	./M	Client Code	MOLQ1193CW	Specimen Type	Tissue
Patient ID	011703250099	Ref. Doctor	AMIT BHATIA	Collection Date	25/03/2017
Specimen ID	MOLQ/B-131/17			Report Date	30/03/2016

SURGICAL PATHOLOGY REPORT

Benign epidermal cyst, Right Upper Lid Cyst.

DIAGNOSIS

BENIGN EPIDERMAL CYST.

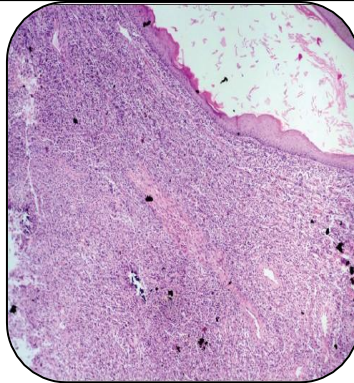

SPECIMEN

Right Upper Lid Cyst.

GROSS

1) Received 1x0.5cm greyish white tissue piece.

Microscopy

- 1) Section examined shows Squamous lining epithelium with keratin flakes, fibrocollagenous tissue, inflammatory cells.
- 2) No granuloma and no malignant cells seen.

Note : All biopsy specimen will be stored for 15 (fifteen)days, block and slides for 5(five) years only from the time of receipt at the laboratory. No request ,for any of the above ,will be entertained after the due date

Reference

- i) Rosai and Ackerman's Surgical Pathology.
- ii) Modern Surgical Pathology.

Gulshan Yadav, MD
Consultant Pathologist